# MUSCLES OF LOWER LIMB



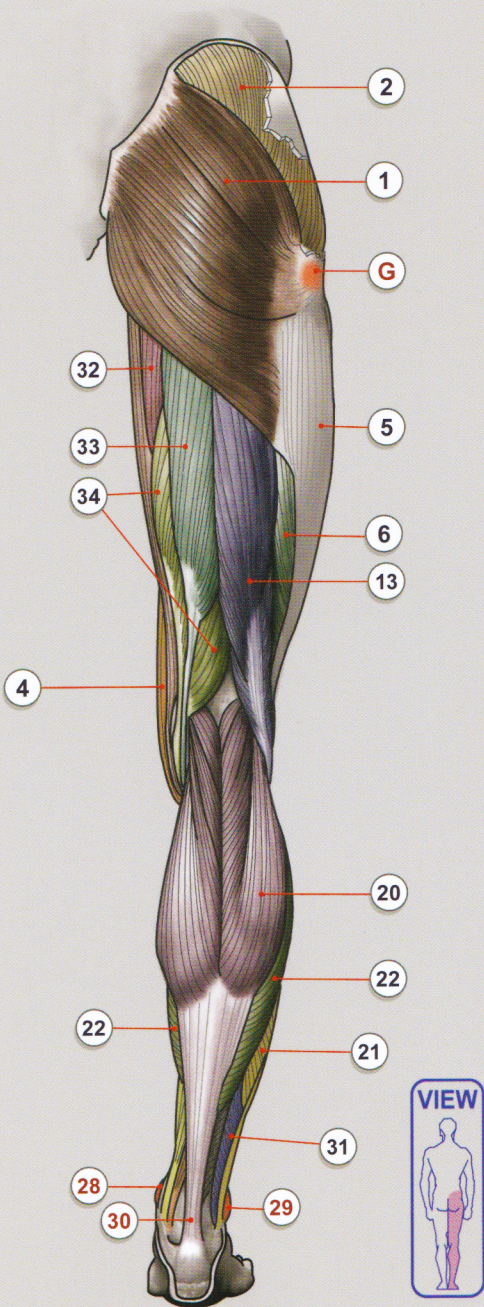

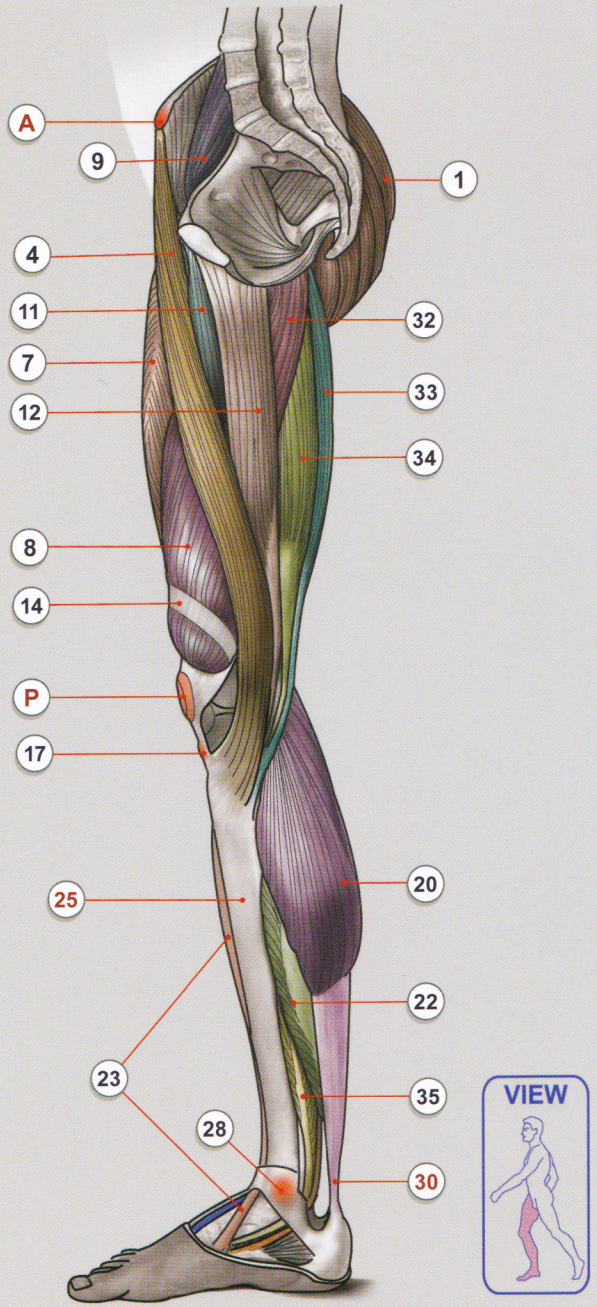

- |    |                           |    |                              |    |                         |
|----|---------------------------|----|------------------------------|----|-------------------------|
| 19 | LATERAL TIBIAL CONDYLE    | 25 | MEDIAL SURFACE OF TIBIA      | 31 | PERONEUS BREVIS         |
| 20 | GASTROCNEMIUS             | 26 | PERONEUS TERTIUS             | 32 | ADDUCTOR MAGNUS         |
| 21 | PERONEUS LONGUS           | 27 | EXTENSOR HALLUCIS LONGUS     | 33 | SEMITENDINOSUS          |
| 22 | SOLEUS                    | 28 | MEDIAL ANKLE (M. MALLEOLUS)  | 34 | SEMIMEMBRANOSUS         |
| 23 | TIBIALIS ANTERIOR         | 29 | LATERAL ANKLE (L. MALLEOLUS) | 35 | FLEXOR DIGITORUM LONGUS |
| 24 | EXTENSOR DIGITORUM LONGUS | 30 | ACHILLES TENDON              |    |                         |



# MUSCLES OF LOWER LIMB



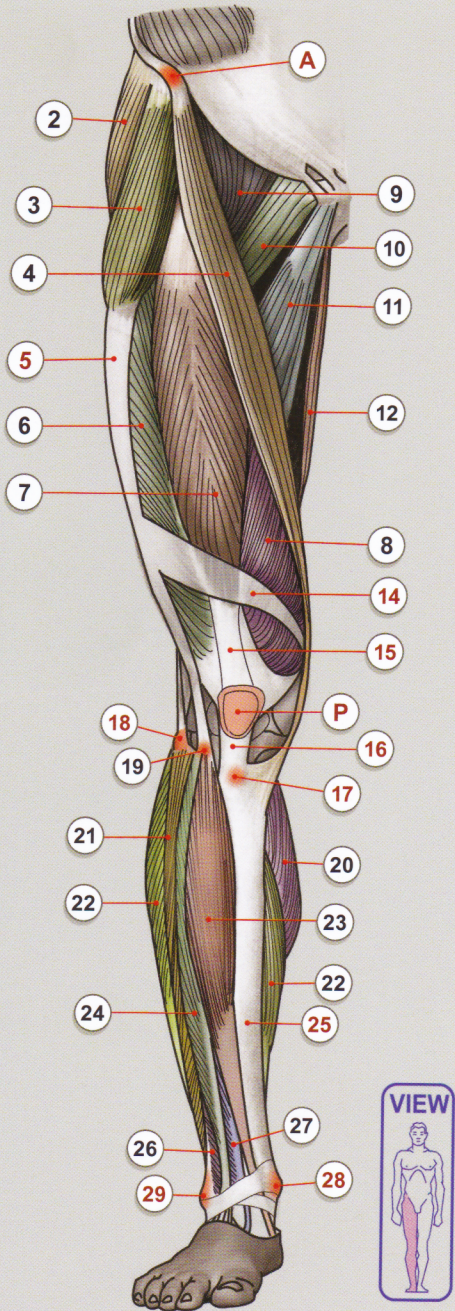

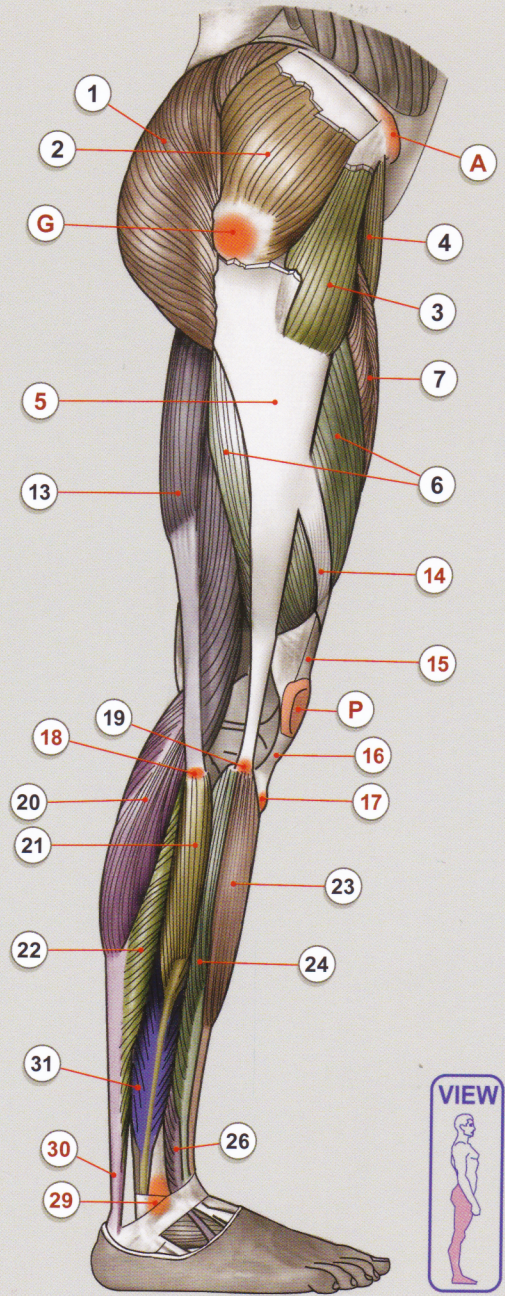

|                               |                           |                             |
|-------------------------------|---------------------------|-----------------------------|
| <b>A</b> A.S.I.S.             | <b>5</b> ILIOTIBIAL BAND  | <b>12</b> GRACILIS          |
| <b>G</b> GREATER TROCHANTER   | <b>6</b> VASTUS LATERALIS | <b>13</b> BICEPS FEMORIS    |
| <b>P</b> KNEE CAP (PATELLA)   | <b>7</b> RECTUS FEMORIS   | <b>14</b> RICHER'S BAND     |
| <b>1</b> GLUTEUS MAXIMUS      | <b>8</b> VASTUS MEDIALIS  | <b>15</b> QUADRICEPS TENDON |
| <b>2</b> GLUTEUS MEDIUS       | <b>9</b> ILIOPSOAS        | <b>16</b> PATELLAR LIGAMENT |
| <b>3</b> TENSOR FASCIAE LATAE | <b>10</b> PECTINEUS       | <b>17</b> TIBIAL TUBEROSITY |
| <b>4</b> SARTORIUS            | <b>11</b> ADDUCTOR LONGUS | <b>18</b> HEAD OF FIBULA    |