SHOULDER MUSCLE (DELTOID) HAS 3 SECTIONS: FRONT (ANTERIOR), MEDIAL (LATERAL) AND BACK (POSTERIOR) PARTS

FRONT



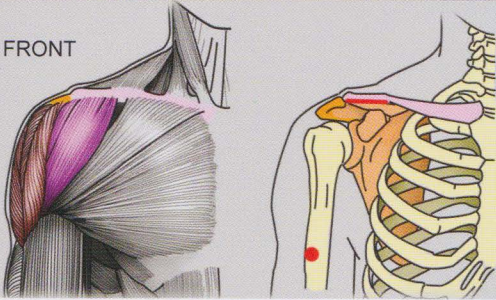

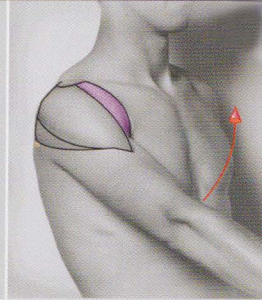

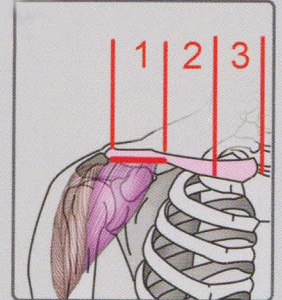

MEDIAL



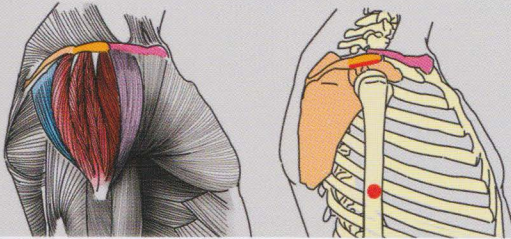

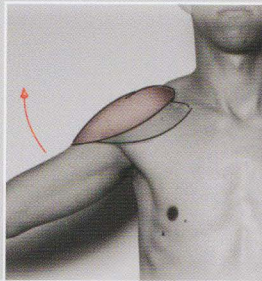

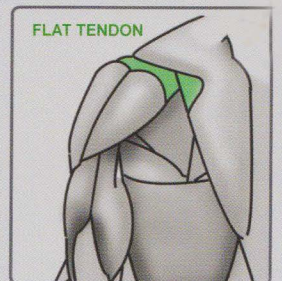

BACK



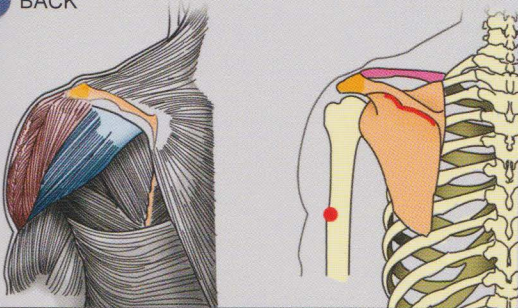

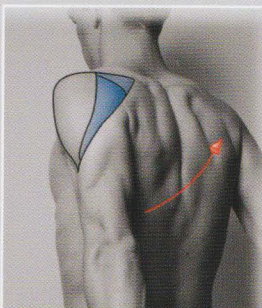

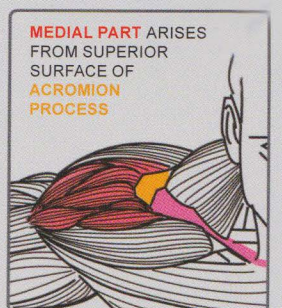

TOP VIEW



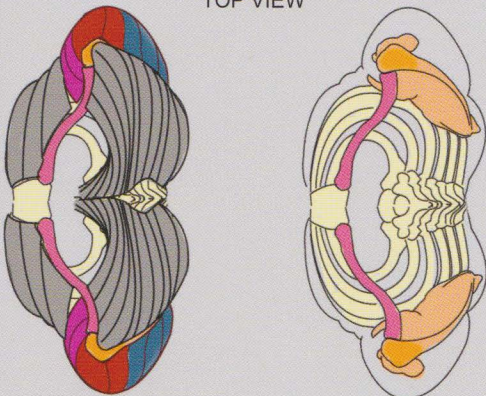

DELTOID INSERTS ON THE DELTOID TUBEROSITY ON MIDDLE OF **THE HUMERUS** BONE!

